



**INTERNATIONAL JOURNAL OF
PHARMACEUTICAL SCIENCES**
[ISSN: 0975-4725; CODEN(USA): IJPS00]
Journal Homepage: <https://www.ijpsjournal.com>



Review Article

A Comprehensive Review On History, Pathogenesis, And Treatment Innovations For Melasma

Adithi P.*, Monika N., Nasiba N. K., Nidhishree S., Nikshep N. S., P. Jeevitha

Department of Pharmaceutics, The Oxford College of Pharmacy, Bengaluru, Karnataka, India

ARTICLE INFO

Received: 26 July 2024

Accepted: 30 July 2024

Published: 31 July 2024

Keywords:

Melasma, hyperpigmentation, topical creams, melanocyte, melanosis, treatment options

DOI:

10.5281/zenodo.13137400

ABSTRACT

A common skin condition ‘melasma’ which is signalized by the occurrence of dark, blotchy patches on sun-stroked areas, especially the face, particularly affecting women during their reproductive years. Despite its prevalence, the true cause of melasma has recorded to remain puzzled, with change in hormone, heat stroke, and genetic factors which has been identified as potential triggers. A comprehensive exploration of melasma is provided in this article, with its historical recognition as a distinct dermatological concern associated with altered hormones and environmental influences being traced. The classification of melasma is summarised in brief, that makes it easier to distinguish between transient and persistent types of its kind on the basis of pigmentation patterns and depth. The cross-work of genetic liability, hormonal fluctuations, and UV radiation in melasma's development is unravelled, highlighting its multifactorial nature. Different treatment methods and options are discussed, ranging from topical creams containing ingredients like kojic acid, azelaic acid, and hydroquinone to advanced therapies like chemical peels and laser treatments. The evaluation parameters and criteria for assessing the quality of topical creams, including their efficacy, safety, and tolerability, are also examined. Despite the challenges in managing melasma due to its complex etiology, ongoing research aims to explore alternative agents and combination therapies for improved outcomes, emphasizing the need for further investigations to enhance treatment strategies and ensure patient safety.

INTRODUCTION

Melasma is a most commonly procured condition of hyperpigmentation issue, resulting in darker, blotchy and uneven skin tone on sun exposed areas, mainly observed on face. Women are more susceptible to this condition

in comparison to men. As it generally appears for the First time during reproductive age or pregnancy¹. Originating from the Greek word “melas”, referring black, characterising the patchy brown clinical representation. This skin ailment is also known as ‘chloasma’, ‘mask of

*Corresponding Author: Adithi P

Address: Department of Pharmaceutics, The Oxford College of Pharmacy, Bengaluru, Karnataka, India

Email ✉: adithiniven@gmail.com

Relevant conflicts of interest/financial disclosures: The authors declare that the research was conducted in the absence of any commercial or financial relationships that could be construed as a potential conflict of interest.



pregnancy' or 'pregnancy mask'. With an exactly unknown etiology of the condition, it still has various triggering factors that influences the development of melasma. Like pregnancy, sun tanning, often use of oral birth controls, steroid administration, intake of improper diet, ovarian tumours, gastrointestinal parasitosis, replacement of hormone, over use of cosmetics and stressful events². Clinical classification of melasma briefly has three types. Classification is done on the basis of the distribution of hyper pigmented lesions ranging as a single lesion or multiple lesions formed symmetrically normally on forehead, cheek, upper lip and chin. The clinical classifications are recognised as, I. The centofacial pattern, where the pigmentation appears on forehead and chin, II. The malar pattern, hyperpigmentation around cheeks. III. The mandibular pattern, Involvement of regions around mandibula³. Further melasma is histologically classified as a. Dermal, b. Epidermal, c. Intermediate, d. Mixed type. This histological classification is based on the Wood's light test ⁴, which is also used for the clinical assessment of melasma⁵. However, melasma can be treated with topical creams. 'Creams,' being the important part of cosmetic products, intended for the topical application for a very long time due to its ease in applying and removal property. Medicated creams have a wide range of applications, including beautifying, cleansing, moisturizing, altering appearance, demalanising, and providing skin protection against infections caused by bacteria and fungus, and healing burns, cuts, wounds, as well as lightening scar marks on the skin. Out of various cosmetic products available today, the topical creams are found out to be more efficient in the treatment of epidermal melasma. Combinations of demelanising agents with varying concentration are incorporated within the cream that are

intended for treatment of melasma for several months to achieve noticeable significant clinical benefits by lightning the patchy appearance on the skin⁶.

History

Individuals of Asian region may have greater susceptibility to pigmentation related skin diseases. Despite having elevated melanin levels in skin, people of Asian descent still facing hyperpigmentation. Melasma is one such condition observed on face. Melanosis, "black degeneration" was the foremost phrase to depict a condition comprising obscuration in the structures viscerals. In 1910, localized skin melanosis was reported and in the following year, the term 'Chloasma' was devised to outline facial discolouration. In 1980, it was speculated that the disease is associated with lack of vitamin C and other etiologies⁷. Dr. G. Pernet initially described melanosis that was limited to the skin in 1910. He presented microscopic slices of skin samples showing early epithelial degradation, slow-growing melanosis cutis, and visible melanocytes. In 1922, the medical literature saw the re-emergence of melanosis cutis, linked with melanotic carcinoma. This connection was highlighted in a case study involving a patient who had experienced central pallor, depigmentation, and the gradual development of a rough, black to dark brown patch of hyperpigmentation on thenar prominence of their left hands thumb over a span of 16 years. Melanised pigmented cells, either superficial or deep, originated in the vicinity of the neural tube to safeguard the central nervous system and later extended into the skin⁷. A case of facial melanosis in 1959 led researchers to conclude that exposure to "cutting" oil was the source of the hyperpigmentation in men. Three melasma patterns are malar, mandibular, and Centro facial, were clinically identified in the 1980s⁷. Early in the 1980s, research on "idiopathic melasma" was conducted in addition to pattern



definition. Among them was melasma unconnected to pregnancy, usage of OCP, prostate cancer treated with diethylbestrol, or conjugated oestrogen usage in hormone replacement therapy

(HRT). The investigation concluded that different treatment suggestions were made depending on the size of the patches and the degree of melanosis⁸.

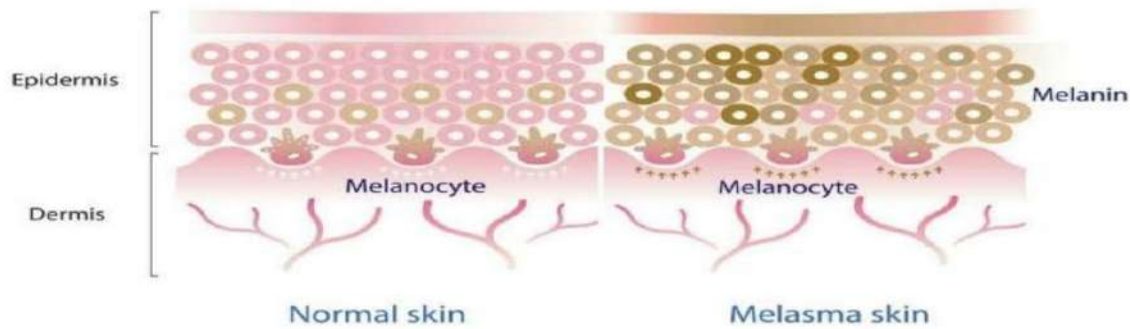

Fig. 1: Comparison between normal and melasma skin

Classification

Based on History

1. Transient type: A transient condition, which is mentioned and resolves within a year after the cessation of hormonal stimulation such as pregnancy or oral contraceptive pills⁴.

2. Persistent type: This condition is characterized by its persistence for over a year after the hormonal stimulus is withdrawn, frequently associated with the influence of UV radiations and other factors.

3. Based on Pattern:

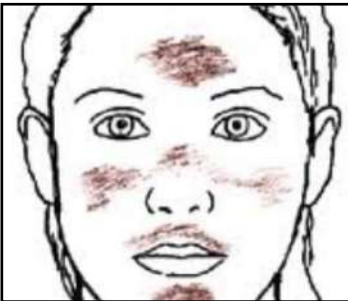
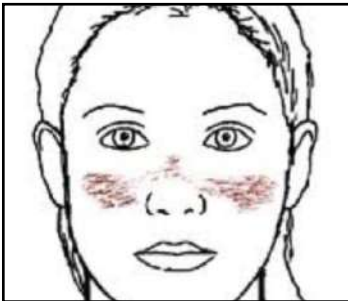

Centrofacial	Malar	Mandibular
		
<p>Melasma typically manifests as dark patches on the cheeks, nose, forehead and upper lip. It's a common skin condition, often exacerbated by sun exposure and hormonal changes.</p>	<p>Malar melasma is specifically characterized by brown patches appearing on the cheeks, resulting in a butterfly-like shape across the cheeks and nose. This type of melasma is commonly observed and often necessitates a combination of topical treatments.</p>	<p>Mandibular melasma is characterized by the passive manifestation of hyperpigmentation, primarily around the jawline or mandible area of the face, often triggered by factors such as sun exposure and hormonal fluctuations.</p>

Fig. 2: Distribution pattern of melasma

Based on Depth:

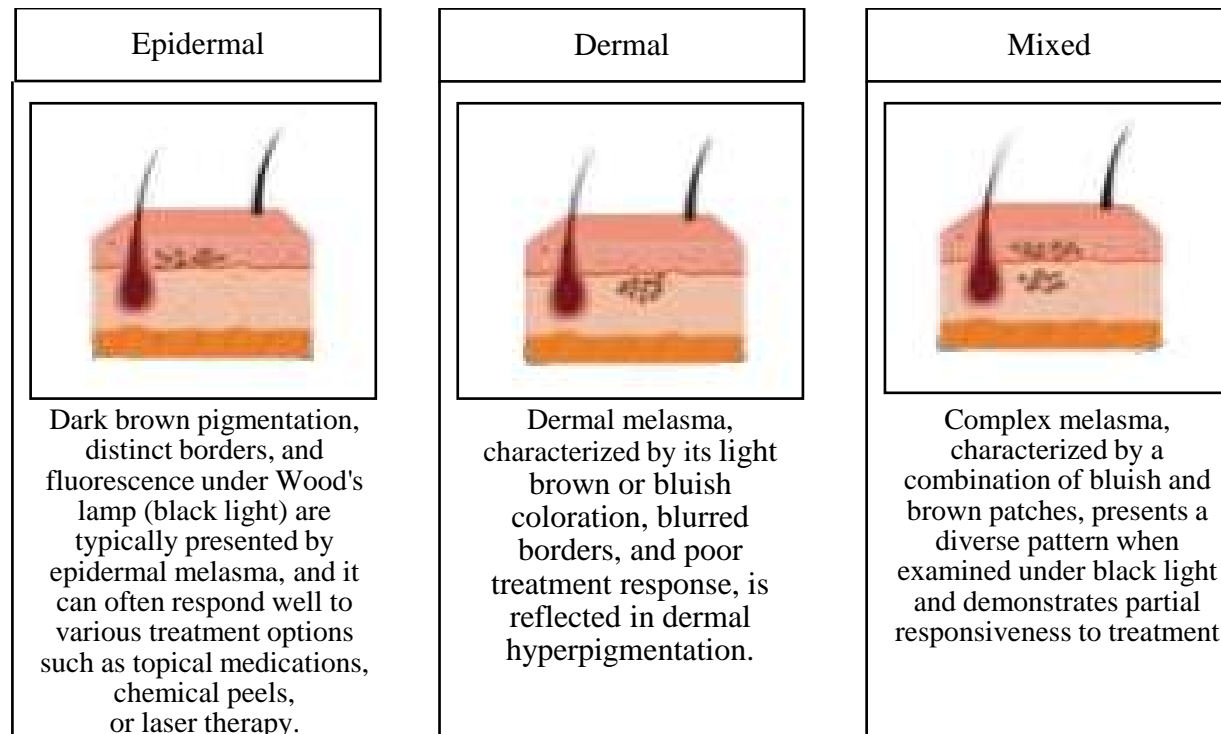

Fig. 3: Types of melasma

Pathogenesis

Genetic Predisposition

Emphasizing the significance of family history as a contributor to melasma development supports the idea of genetic predisposition. Despite this, no gene association studies have been conducted on melasma up to date. Some studies report a 55-64% occurrence of a positive family history among melasma patients across worldwide⁸. Patients having Fitzpatrick skin types (FST) II and III exhibit a lower likelihood of having positive family history compared to those who have darker skin types (IV-VI)⁹. Considerable variation exists in melasma prevalence across diverse ethnic populations¹. An Indian study reported a positive family predisposition in 20% of cases⁹. Epidemiological indicators suggest facial melasma likely follows a dominating inheritance pattern, with exposure factors triggering disease

development in genetically vulnerable individuals¹⁰. Thus, abnormal gene expression is speculated to hold significant implications in the melasma pathogenesis.

Hormonal Influence

Melasma is more prevalent in females than males, with country-specific variations in female to male ratios (e. g., 4:1 in India and 21:1 in Singapore). This female dominance implies a potential involvement of female sex hormones in the onset of melasma, as evidenced by the increased prevalence during pregnancy, use of oral contraceptive and other hormonal therapies⁹. In the last trimester of pregnancy, melanogenesis stimulations increase, with sex steroids inducing melasma synergistically with UV exposure. In men finasteride, an anti-androgen is the one that might trigger melasma¹¹.

The mechanism of action for female sex hormones (oestrogen and/or progesterone) in

hyperpigmentation has not been thoroughly explored. Some studies suggest that, Oestrogen enhances melanin synthesis in melanoma cells by activating the cAMP- protein kinase A (PKA) pathway. Recent investigation identifies PDZ domain containing 1(PDZK1) protein as a mainstream mechanism of oestrogen in melasma, with heightened expression in the hyper pigmented skin of melasma patients¹¹. Various studies examining hormonal profiles in melasma patients have also revealed significantly elevated luteinizing hormone levels and decreased serum oestradiol, indicating subtle signs of mild ovarian dysfunction. A noteworthy correlation has been noted between thyroid autoimmunity and melasma¹².

UV radiation

The primary catalyst and exacerbating element in melasma, the UV component of sunlight, is stood as, leading to an elevation in melanosomes and focal melanocyte hyperplasia. Heightened melanogenic activity is directly triggered by UV radiation, resulting in the development of epidermal pigmentation, which is more pronounced in regions affected by melasma than in adjacent skin^{8, 9}. Chiefly, melanogenesis is triggered by UVA and UVB radiations, while notably lower melanogenic potential is exhibited by infrared radiation and visible light. It is

suggested by epidemiologic studies that some patients with melasma may be triggered or exacerbated by sun exposure alone or sun exposure during pregnancy ^{9, 12}. The strong support of the role of UV radiation in the development of melasma by clinical evidence is indicated by the improvement shown by many patients during the winter compared to the summer. The levels of dermal stem cell factor and alpha melanocyte stimulating hormone in the skin are raised by UV radiation, which potentially accounts for the increased melanocytosis and melanogenesis, respectively¹¹. By the binding of α -MSH to its receptor, melanogenesis is stimulated¹⁰. The pathogenesis of melasma has been implicated with the increased proliferation of dermal vasculature and the upregulation of proangiogenic factors such as vascular endothelial growth factor (VEGF), basic fibroblast growth factor (bFGF), and interleukin (IL-8) induced by UV irradiation. The role of mast cells in the pathogenesis of melasma has been highlighted, with the ability of mast cells to induce vascular proliferation by secreting various dermal proangiogenic factors like VEGF, FGF-2, and TGF-B, thereby enhancing melanogenesis in melasma¹³.

Treatment

MILD	MODERATE	SEVERE
<ul style="list-style-type: none"> In the initial stage, pigmentation is situated in the outer layer of the skin and can be effectively addressed with creams. 	<ul style="list-style-type: none"> Persistent pigmentation that has penetrated into the deeper layers of the skin requires treatment with topical creams, <u>4-6 chemical peels, and 1 session of laser therapy.</u> 	<ul style="list-style-type: none"> Persistent pigmentation that has penetrated into the deeper layers of the skin requires treatment with creams, <u>4-6 chemical peels, and 1 session of laser therapy.</u>

Fig. 4: Therapy phases

Kojic acid

The organic acid which is yielded from carbohydrate sources by variety of microorganisms in the presence of oxygen (aerobic process) 14. It is naturally obtained from fungal products of Trichocomaceae family mainly from the species of *Penicillium* and *Aspergillus* 15. Kojic acid is mainly found in food and is ingested by human 16. It is a skin-lightening ingredient, ultra violet filter and proven clinically to use in the patients suffering from hyper pigmentary disorder such as solar lentigines, melasma, freckles, and postinflammatory pigmentation 17. Melasma and hyperpigmentation are caused by the aggregation of tyrosine and melanin in cells. Kojic acid in cosmetic industry is used as tyrosinase inhibitor hence used in managing melasma and hyperpigmentation which acts as skin lightning/depigmenting agent 15, 17.

Liquorice

The liquorice plant (*Glycyrrhiza glabra* L.) also known as gancao, grandfather herb, is one of the main plant used in the Ayurvedic system of medicine for its amazing pharmacological activities which has been proven and reported. It is a plant that persists for several years, and is not a seasonal plant available in all the different seasons 18. Liquorice consists of many active constituents and mainly roots of liquorice are used for their therapeutic efficacy some of which are flavonoids, liquiritigenin, isoliquiritigenin (ISL), liquiritin and glycyrrhizin (glycyrrhizic acid) 19. A constituent derived from the root extract of licorice (*Glycyrrhiza glabra*), glabridin has many remarkable effects on skin foremost inhibition of melanogenesis, glabridin effectively inhibits tyrosinase activity in melanoma cells by this it helps to regulate skin pigmentation and prevents excessive synthesis of melanin and also has anti-inflammatory activity 20. Another liquorice

derivative, Liquiritin, has demonstrated promise in treating melasma in a clinical investigation.

Azelaic acid

It has been reported that azelaic acid (AZA) constitutes naturally occurring straight-chain saturated dicarboxylic acid that competitively inhibits tyrosinase and melanin biosynthesis by direct interference 21, 22. Beneficial effects in treating melasma have been documented with AZA cream, which when applied twice daily exhibits anti-proliferative properties and targets selective hyperactive melanocytes, inhibiting both tyrosinase and enzymes of mitochondrial oxidoreductase with minimal impact on normally pigmented skin 3, 5. Various studies have demonstrated that AA treatment is either less effective or equally effective as HQ, making it a viable alternative for individuals intolerant to HQ 13.

Hydroquinone

Among the various agents employed over time for treating melasma, hydroquinone (HQ) stands out as one of the most effective 1. Hydroquinone (HQ; 1, 4-dihydroxybenzene) is a hydroxyphenol along with catalytic amounts of dopa, competes with tyrosine, the natural substrate of tyrosinase. This competitiveness inhibits the enzymatic oxidation of tyrosine to dopa, consequently halting the generation of melanin 21, 22. HQ concentrations ranging from 2–4% are commonly used either alone or in combination creams. Concentrations exceeding 5% are not recommended due to their severe irritancy without improved efficacy 5. Concentrations of 4% and 5% are highly effective but moderately to strongly irritant 21. Some have also suggested that it may induce melanocyte destruction and melanosome degradation directly. Despite its high efficacy and availability in various concentrations, it may induce irritant dermatitis in certain individuals, and prolonged usage can result in exogenous ochronosis 13.

Vitamin C and E



Vitamin E appears to complement Vitamin C's effects synergistically in this regard³. Alpha-tocopherol present in tissues, membranes, and plasma and the most prevalent vitamin E derivative in humans. It demonstrates photoshielding effects and induces toning through tyrosinase inhibition¹³. Ascorbic acid (vitamin C) along with two biologically active forms of vitamin E, (α -tocopherol and γ -tocopherol), are detected in the skin. Excess exposure to the UV light will lead to the depletion of these vitamins from the skin. Vitamins C, E, and carotene demonstrate antioxidant properties, aiding in the prevention of UVB- and UVA-induced phototoxic reactions²³. However, the ability of this to reduce melanogenesis is comparatively less than that of HQ. The union of Vitamin C and Vitamin E significantly enhances the inhibition of melanogenesis compared to using Vitamin C alone¹⁰.

Corticosteroids

Corticosteroids have anti-inflammatory properties and can prevent pigmentation by non-selectively suppressing melanogenesis. When used as monotherapy, corticosteroids are unlikely to be more effective than depigmenting drugs. Based on available data, corticosteroids can decrease melanogenesis on their own, but they haven't been shown to provide long term advantages in the treatment of melasma. In addition, stretch marks, hypopigmentation, acne, telangiectasias [spider veins], and epidermal atrophy might result from prolonged steroid use⁸. By reducing the melanocytes' overall secretory and metabolic activity, they prevent the creation of melanin without destroying the cells⁵.

Retinoids

Topical retinoids are also proven to be useful in the treatment of melasma, with keratinocyte turnover being suggested as the mechanism. A small sentinel research conducted in 1993 revealed that melasma pigmentation might be dramatically

reduced by using 0.1% of tretinoin cream. Relevant research has validated the effectiveness of 0.1% tretinoin cream in treating melasma in persons with darker skin tones²³. Initially used in conjunction with HQ to increase HQ's penetration. Tretinoin's capacity to disrupt pigment transfer, disperse keratinocyte pigment granules, and speed up epidermal turnover²⁴.

Tranexamic acid

Tranexamic acid (TA) is a lysine analog that's been in use for more than 30 years now as an antifibrinolytic drug. By impeding plasminogen's attachment to keratinocytes, it suppresses plasmin activity induced by UV radiation in keratinocytes. This leads to a reduction in prostaglandin synthesis and free arachidonic acid, which in turn lowers melanocyte tyrosinase activity¹².

Chemical Peel

Chemical peeling agents primarily work by eliminating melanin rather than inhibiting melanocytes or melanogenesis, making them generally well handled by subjects with lighter skin tones²². Dermatologists, however, are wary of using chemical peels on patients from darker racial/ethnic backgrounds since they may exacerbate melasma and cause post-inflammatory hyperpigmentation²², ¹⁰. Chemical exfoliation efficacy in treating melasma can vary, with some cases improving while others worsen due to post-inflammatory hyperpigmentation³, ⁵. Glycolic acid (GA) peels are widely favoured for treating melasma due to their perceived effectiveness, ease of administration, safety, minimal downtime, and low risk of scarring, hyperpigmentation, or persistent erythema, while salicylic acid being a safer alternative for individuals with sensitive or darker skin²², ¹⁰. Recent investigations have explored combination peel treatments. A study found that a blend of 20% and 10% salicylic acid and mandelic acid respectively was as effective as 35% GA for Fitzpatrick skin types IV and V patients. Common adverse reactions across all peel



types include persistent post-peel erythema and the potential for infection^{8, 22}.

Laser Therapy

The rationale behind utilizing lasers to address pigmentary disorders is rooted in the concept of selective photothermolysis, where specific light wavelengths emitted by lasers are absorbed by particular cell or tissue types. Over time, a variety of laser treatments have been explored for melasma, yielding mixed outcomes²². The use of laser therapy for melasma is thought to be a promising replacement for conventional techniques. While the topic is still in debate, it's crucial to evaluate its current supremacy. Laser therapy work on by disorganising the melanin granules in the overlying dermis, which is then engulfed by macrophages²³. With differing degrees of effectiveness, laser therapy has been examined recently as a therapeutic option for

melasma. This is because lasers use thermal energy to target specific chromophores in the skin. Because non-ablative lasers are less likely to induce inflammation and, consequently, less post-inflammatory pigment alteration (PIPA), they are being considered as a potential treatment for melasma⁸. Due to potential adverse effects such as hyperpigmentation, mild scarring, and atrophy associated with laser treatment, the role of lasers in treating melasma remains uncertain¹⁰. Various lasers utilized for treating melasma are as follows: Fractional photothermolysis (FP) has been applied to melasma treatment, employing fractional lasers for pigmented lesions, including melasma. Q-Switched Nd: YAG stands out as the most frequently employed laser for melasma treatment. The duration of treatment ranges from 5 to 10 sessions with a week's interval¹².

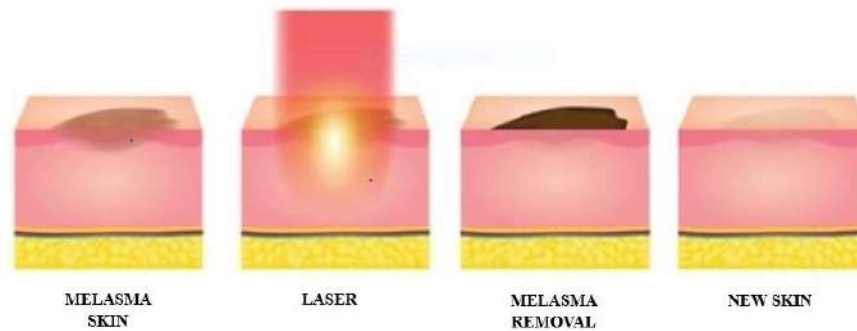

Fig.5 Laser removal melasma

Classification of Cream

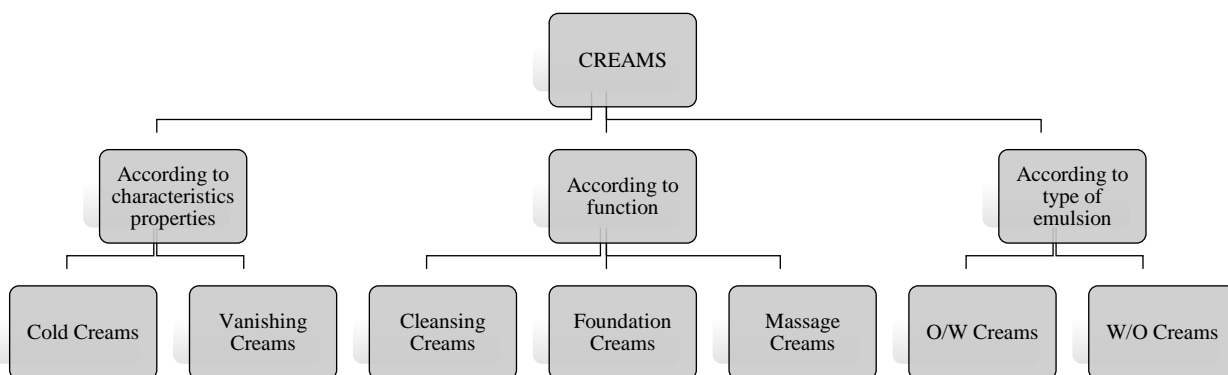

Fig.6: Types of cream

Evaluation of cream

1. Organoleptic characteristics:

The cream colour, scent and appearance were assessed for its organoleptic characteristics⁶.

2. Spreadability:

The spreadability of cream is assessed using glass slide apparatus²⁴. Where an excess amount of cream is sandwiched between two slides, and a pressure is applied to the slide for 5 minutes to condense the sample to a homogenous thickness²⁵. The period taken for the two slides to separate is then measured in seconds as a measure of spreadability²⁶. A shorter separation time indicates better spreadability²⁷. This process is described by the formula,

$$S = w \cdot l / t,$$

Where,

S represents spreadability in g cm/sec,

w denotes the weight on the top slide in grams,

l indicates the length of the slide in cm, and

t signifies the duration taken in seconds²⁸.

The effectiveness of the formulation depends on how well it spreads when applied to the affected areas of the skin²⁹.

3. Irritancy test:

An area of 1 sq. cm was marked on back of the left-hand side, where the cream was put on and application was recorded⁶¹. Irritation, erythema, and edema to be monitored periodically for 24 hours, and any observations were recorded²⁹.

4. Homogeneity:

Homogeneity was assessed through visual inspection to evaluate appearance and to detect any potential clogs²⁷.

5. Dye test:

The cream is mixed with scarlet red dye for the test⁶. A droplet of the mixture is studied under a microscope after being placed on a

tiny glass slide, covered with a cover slip²⁴. If red disperse droplets are seen against a colourless background, it indicates an O/W type cream. Conversely, in W/O type cream, the dispersed particles appear colourless²⁸.

6. **PH determination:** After dissolving 0.5 grams of the cream using 50 ml of purified distilled water, the pH was determined using an electronic pH tester that had been calibrated with a standard buffer solution³⁰.

7. Saponification value:

Reflux 2 grams of the substance with 25 ml of 0.5 N alcoholic potassium hydroxide for duration of 30 minutes²⁷. Next, 1ml of phenolphthalein is introduced, and it is promptly titrated with 0.5 N HCl²⁸. Record the volume as 'a'. The process is then repeated without the substance, and the volume is noted as 'b'²⁶. The saponification value can be calculated using the formula:

$$(b - a) \cdot 28.05 / w,$$

Where,

'w' represents the weight of the substance in grams.

'a' represents the volume of titre in ml

'b' represents volume of blank in ml

8. Acid value:

Dissolve 10 grams of the substance in a precisely measured 50 ml of alcoholic mixture and solvent ether²⁶. Set up the flask to a reflux condenser and gently heat until the sample is fully dissolved. Then, add 1 ml of phenolphthalein and titrate with 0.1N NaOH until a faint pink colour appears upon agitation for 30 seconds²⁷. The acid value can be calculated using the formula:

$$\text{Acid value} = n \cdot 5.61 / w,$$

Where,

'n' represents the volume of 0.1N NaOH used

'w' is the weight of the substance²⁹.

9. Ease of removal:



The manageability of the creams was evaluated by cleansing the treated area with tap water. The effectiveness of the formulation is dependent on how well it spreads when applied to the affected areas of the skin. Additionally, when the cream is applied to the skin, it is completely absorbed and provides a cooling effect. It can be easily washed off in water without requiring rubbing³¹.

10. Viscosity:

Uniform viscosity in creams is crucial for maintaining quality throughout the manufacturing process, according to the Non-Newtonian nature, viscosity should remain constant over their shelf life. Tools such as the Brookfield viscometer or Ford viscosity cup are employed to measure viscosity, and if it shows high viscosity, adjustments like incorporating additional fatty materials or emulsifiers can be made to correct it^{6, 25}.

11. Test for microbial propagation:

Agar media is first prepared, followed by inoculating agar plates using the steak plate method with the formulated cream, while a control is prepared without the cream. Subsequently, the plates are incubated for twenty-four hours at 37°C. Following the incubation period, the plates are removed, and the microbial propagation is examined and compared with the control^{24, 31}.

CONCLUSION

The resolute dysfunction of the epidermal-melanin unit with the disarray of the melanogenesis, results in the recurring pigmentation on the skin leading to the formation of untidy patches of melasma. Thus, managing of melasma can indeed be a challenging task and demands prolonged treatment over a period of time with topical agents. While the skin being one of the sensitive and the most accessible part of the

body, that can get significantly vulnerable to allergies and injuries. In cases where topical agents are used, they may develop few adverse effects on the skin surface, often making the outcome unsatisfactory; although hydroquinone remains the highest standard of topical treatment for melasma. But hydroquinone, retinoic acid, and corticosteroids in triple combination are recommended as the first-line topical treatment for this pigmentary disorder. Along with these agents newer topical agents are newly developed which are potentially compatible, individually as well as in combinations, that are prescribed for the inhibition of the distorted melanogenesis and the same are opted in the successive therapy in the management of melasma. Several experimental studies are on process despite the lack of evidences for their safety and efficiency. Their prospective role in the management of melasma has been suggested by in-vivo and in-vitro experimental setups, but the majority of controlled clinical studies are deficient and will be desperately needed in the future.

REFERENCE

1. Lee AY. An updated review of melasma pathogenesis. *Dermatologica sinica*. 2014 Dec 1;32(4):233-9.
2. Handel AC, Miot LD, Miot HA. Melasma: a clinical and epidemiological review. *Anais brasileiros de dermatologia*. 2014 Sep;89:771-82.
3. Katsambas A, Antoniou CH. Melasma. Classification and treatment. *Journal of the European Academy of Dermatology and Venereology*. 1995 Jun 1;4(3):217-23.
4. Bandyopadhyay D. Topical treatment of melasma. *Indian journal of dermatology*. 2009 Oct 1;54(4):303-9.



5. Shankar K, Godse K, Aurangabadkar S, Lahiri K, Mysore V, Ganjoo A, Vedamurty M, Kohli M, Sharad J, Kadhe G, Ahirrao P. Evidence-based treatment for melasma: expert opinion and a review. *Dermatology and therapy*. 2014 Dec;4:165-86.
6. Chauhan L, Gupta S. Creams: a review on classification, preparation methods, evaluation and its applications. *Journal of drug delivery and therapeutics*. 2020 Oct 15;10(5-s):281-9.
7. Syder NC, Elbuluk N. The history of melasma: Its roots and evolution. *Dermatological Reviews*. 2023 Feb;4(1):5-11.
8. Ogbachie-Godec OA, Elbuluk N. Melasma: an up-to-date comprehensive review. *Dermatology and therapy*. 2017 Sep;7:305-18.
9. Liu W, Chen Q, Xia Y. New mechanistic insights of melasma. *Clinical, cosmetic and investigational dermatology*. 2023 Dec 31:429-42.
10. Maddaleno AS, Camargo J, Mitjans M, Vinardell MP. Melanogenesis and melasma treatment. *Cosmetics*. 2021 Sep 2;8(3):82.
11. T Jadotte Y, A Schwartz R. Melasma: insights and perspectives. *Acta Dermatovenerologica Croatica*. 2010 Feb 1;18(2):0-.
12. Sarkar R, Arora P, Garg VK, Sonthalia S, Gokhale N. Melasma update. *Indian dermatology online journal*. 2014 Oct 1;5(4):426-35.
13. Mahajan VK, Patil A, Blicharz L, Kassir M, Konnikov N, Gold MH, Goldman MP, Galadari H, Goldust M. Medical therapies for melasma. *Journal of cosmetic dermatology*. 2022 Sep;21(9):3707-28.
14. Bečlik A. Kojic acid. In *Advances in carbohydrate chemistry* 1956 Jan 1 (Vol. 11, pp. 145-183). Academic Press.
15. Saeedi M, Eslamifar M, Khezri K. Kojic acid applications in cosmetic and pharmaceutical preparations. *Biomedicine & Pharmacotherapy*. 2019 Feb 1; 110:582-93.
16. Badar R, Yaqoob S, Ahmed A, Shaor QU. Screening and optimization of submerged fermentation of aspergillus species for kojic acid production.
17. Phasha V, Senabe J, Ndzotoyi P, Okole B, Fouche G, Chuturgoon A. Review on the use of kojic acid—A skin-lightening ingredient. *Cosmetics*. 2022 Jun 15;9(3):64.
18. Damle M. *Glycyrrhiza glabra* (Licorice)-a potent medicinal herb.
19. Hasan MK, Ara I, Mondal MS, Kabir Y. Phytochemistry, pharmacological activity, and potential health benefits of *Glycyrrhiza glabra*. *Heliyon*. 2021 Jun 1;7(6).
20. Yokota T, Nishio H, Kubota Y, Mizoguchi M. The inhibitory effect of glabridin from licorice extracts on melanogenesis and inflammation. *Pigment cell research*. 1998 Dec;11(6):355-61.
21. Kwon SH, Park KC. Melasma and common pigmentary dermatoses in Asian individuals and an overview of their treatment. *J Clin Investigat Dermatol*. 2014;2(1):8.
22. Gupta AK, Gover MD, Nouri K, Taylor S. The treatment of melasma: a review of clinical trials. *Journal of the American Academy of Dermatology*. 2006 Dec 1;55(6):1048-65.
23. Sehgal VN, Verma P, Srivastava G, Aggarwal AK, Verma S. Melasma: treatment strategy. *Journal of Cosmetic and Laser Therapy*. 2011 Dec 1;13(6):265-79.
24. Akshay MK, Muley SS, Kolhe SD. FORMULATION AND EVALUATION MOISTURISING OF POLYHERBAL COLD CREAM.
25. Bhide MM, Nitave SA. Formulation and evaluation of polyherbal cosmetic cream. *World J. Pharm. Pharm. Sci*. 2016;5(1):1527-36.

26. Kumar A, Divyansh NA, Shukla R, Singh GP. Formulation and Evaluation of Herbal Moisturizing Cream. *IJPPR*. 2022 Aug;25(1):9-16.
27. Sharma AN, Banyal MA, Gupta JY, Joshi SW. Formulation and evaluation of herbal cold cream. *IJARIE*. 2019;9(3):2578-87.
28. Pawar MS, Bhagat MV, Jadhav MV, Rode MA. FORMULATION AND EVALUATION OF MOISTURIZING CREAM.
29. Sirsat SV, Rathi NM, Hiwale AS, Shelke PB. A review on preparation and evaluation of herbal cold cream. *World Journal of Pharmaceutical Research*. 2022 Mar 8;11(5):690-7.
30. Valarmathi S, Kumar MS, Sharma V, Imran M. Formulation and Evaluation of Herbal Face Cream. *Research Journal of Pharmacy and Technology*. 2020;13(1):216-8.
31. Maru AD, Surawase RK, Bodhe PV. Development and evaluation of moisturizing cream containing rice bran wax. *Research Journal of Topical and Cosmetic Sciences*. 2012;3(2):404.

HOW TO CITE: Adithi P., Monika N., Nasiba N. K., Nidhishree S., Nikshep N. S., P. Jeevitha., A Comprehensive Review On History, Pathogenesis, And Treatment Innovations For Melasma, *Int. J. of Pharm. Sci.*, 2024, Vol 2, Issue 7, 2230-2241. <https://doi.org/10.5281/zenodo.13137400>

